# What is the best diagnosis?

- A. Glomus tumor
- B. Angioleiomyoma
- C. Spiradenoma
- D. Trichoblastoma
- E. Palisaded and encapsulated neuroma

# Spiradenoma

# Pearls



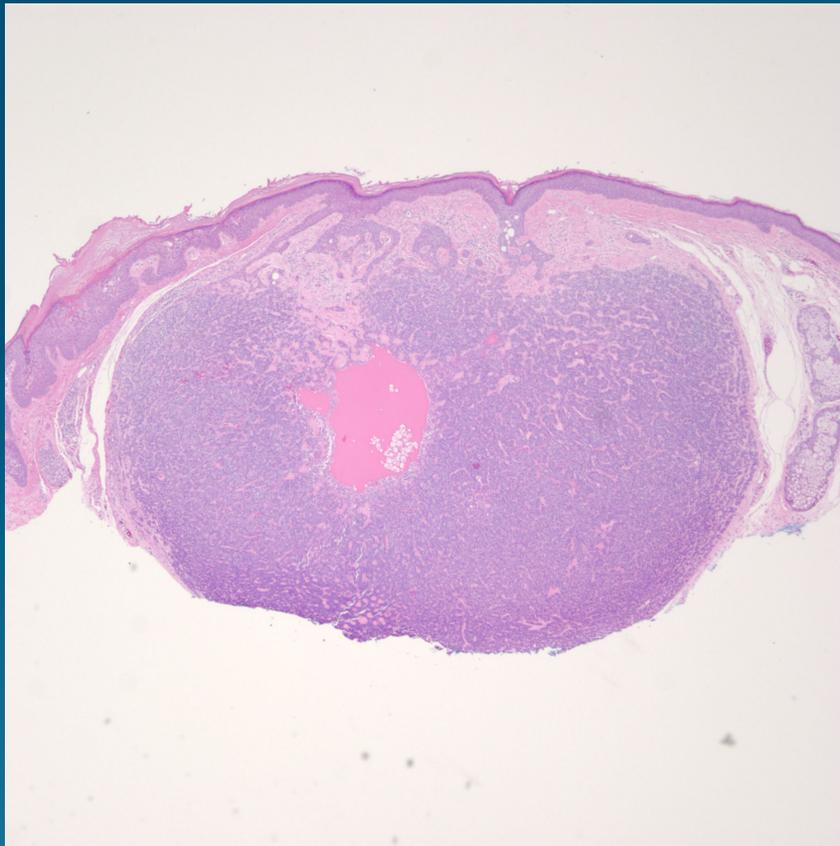

- Circumscribed dermal neoplasm composed of basaloid cells admixed with increased capillary sized vessels
- Scattered lymphocytes present with basaloid cells
- Cytologically bland